

Cardiac electronic implantable devices after tricuspid valve surgery

Raphaël P Martins, Vincent Galand, Christophe Leclercq, Jean-Claude

Daubert

► To cite this version:

Raphaël P Martins, Vincent Galand, Christophe Leclercq, Jean-Claude Daubert. Cardiac electronic implantable devices after tricuspid valve surgery. Heart Rhythm, 2018, 15 (7), pp.1081-1088. 10.1016/j.hrthm.2018.01.015 . hal-01812224

HAL Id: hal-01812224 https://univ-rennes.hal.science/hal-01812224

Submitted on 20 Sep 2018

HAL is a multi-disciplinary open access archive for the deposit and dissemination of scientific research documents, whether they are published or not. The documents may come from teaching and research institutions in France or abroad, or from public or private research centers. L'archive ouverte pluridisciplinaire **HAL**, est destinée au dépôt et à la diffusion de documents scientifiques de niveau recherche, publiés ou non, émanant des établissements d'enseignement et de recherche français ou étrangers, des laboratoires publics ou privés.

Cardiac electronic implantable devices after 1 tricuspid valve surgery 2 3 4 **Authors:** 5 Raphaël P. Martins, MD, PhD^{1,2,3} Vincent Galand, MD,^{1,2,3} Christophe Leclercq, MD, PhD, 6 ^{1,2,3} Jean-Claude Daubert, MD,^{1,2,3} 7 8 Working group address: 9 1 CHU Rennes, Service de Cardiologie et Maladies Vasculaires, Rennes, F-35000, France 10 2 Université de Rennes 1, CIC-IT 1414, F-35000, France 11 3 INSERM, U1099, Rennes, F-35000, France 12 13 14 **Corresponding author:** Raphaël P. Martins, Service de Cardiologie et Maladies Vasculaires, CHU de Rennes, 2 rue 15 Henri Le Guilloux, 35000 Rennes, France. Tel: + 33 299 282 507, Fax: +33 299 282 529, 16 email : raphael.martins@chu-rennes.fr 17 18 Short title: Device implantation after tricuspid valve surgery 19 Word counts: 5508 20 Type: Contemporary Review 21 22 Conflicts of interests: None. 23

24 Abstract

The demand for tricuspid valve (TV) surgery has increased continuously these last years. 25 Recent registry data have confirmed that TV repair or replacement carry an increased risk of 26 conduction disorders requiring permanent pacemaker implantation, specifically for patients 27 having multivalve surgery. The implantation of an endocardial right ventricular lead in those 28 29 patients may impair TV function, and some other approaches may be discussed to avoid 30 traversing the valve. This contemporary review describes the different options currently available for patients requiring pacemaker or defibrillation leads implantation after TV 31 32 surgery.

33

34 Keywords

35 Tricuspid valve; Implantation; Pacemaker; Implantable Cardioverter-Defibrillator; Surgery

ER CAN

36 **INTRODUCTION**

Following the evolution of clinical indications,^{1, 2} the demand for surgery of the tricuspid 37 valve (TV) has increased continuously. In the United States, the annual number of TV 38 surgical procedures almost tripled between 2000 and 2010, the majority combined with left-39 sided valve surgery.³ Treatment options include TV repair and TV replacement with a 40 bioprosthesis or a mechanical valve when repair is not feasible¹. Recent registry data have 41 confirmed that TV surgery carries an increased risk of conduction disorders leading to 42 permanent pacemaker implantation.^{4, 5} The risk is doubled among patients undergoing 43 multivalve surgery. The implantation of cardiac implantable electronic devices, mostly 44 pacemakers after TV surgery involves technical difficulties which must be known to the 45 implanters in order to select the best technical option in the individual patient. Several 46 approaches have been reported: epicardial leads, standard endocardial leads, his-bundle 47 pacing, leadless pacing, or coronary sinus leads. This paper reviews the current trends in 48 tricuspid valve surgery, the need for permanent pacing after surgery including clinical 49 50 indication and timing, and the technical options for device implantation, discussing the advantages and disadvantages of each technique. Practical recommendations are provided. 51

52

53 TRICUSPID VALVE SURGERY: CURRENT TRENDS

Based on expert opinion (Level of evidence: C), the 2017 ESC¹ and 2014 AHA/ACC² 54 guidelines for the management of patients with valvular heart disease gave a class I 55 56 recommendation for TV surgery for i) patients with severe primary or secondary tricuspid regurgitation (TR) undergoing left-side valve surgery; ii) symptomatic patients with severe 57 isolated primary TR without severe right ventricular (RV) dysfunction; iii) symptomatic 58 patients with severe tricuspid stenosis (TS) or patients with severe TS undergoing left-side 59 valve surgery. In addition, surgery should be considered (Class IIa) for iv) patients with 60 moderate TR undergoing left-side valve surgery patients; v) patients with mild to moderate 61 secondary TR with tricuspid annular dilatation or prior evidence of right heart failure 62 undergoing left-side valve surgery; vi) patients with asymptomatic or mildly symptomatic 63 severe isolated primary TR and progressive RV dysfunction. As TV disease is rarely isolated, 64 most surgical procedures are combined with left-side valve surgeries. 65

66 Treatment options for TV surgery include valve repair with or without annuloplasty ring and 67 in case of unrepairable valvular lesions or late failed repair, TV replacement with a 68 bioprosthesis or a mechanical valve. The two types of valves have similar long-term clinical 69 outcome.⁶⁻⁹ In clinical practice, like for left-heart valves, bioprostheses are generally preferred

in patients over 65 years and mechanical valves in younger patients with need to continuous 70 anticoagulation. Temporal trends of TV surgery were recently analysed in the STS (Society of 71 Thoracic Surgeons) database.³ Over the last decade, 54735 patients underwent TV surgery in 72 the US. The annual number of TV surgeries almost tripled between 2000 and 2010, the 73 majority combined with other major surgical procedures (85.7%), mainly mitral valve 74 surgery. The proportion of valve repairs increased from 84.6% in 2000 to 88.9% in 2010 with 75 76 a parallel decline in TV replacements. The most common type of valve repair was annuloplasty alone (75.5%) and most TV replacements were performed using bioprostheses 77 (81.5%). Despite increasing age and comorbidity, there was a gradual decrease in operative 78 mortality from 10.6% to 8.2% during the study period, although concomitant procedures 79 involving multiple valves or CABG were associated with an increased risk of mortality 80 compared with isolated TVS. 81

82

83 NEED FOR PERMANENT PACING AFTER TRICUSPID VALVE SURGERY

84 *Trends and indication of permanent pacemaker implantation*

Tricuspid valve surgery carries a significant risk of conduction disorders requiring permanent 85 pacemaker implantation (PPI). The implantation rate tended to decrease over time from 13-86 22% before 2000⁴ to 5-11% in the recent years,¹⁰ but rates as high as 27% have been recently 87 described after TV replacement.¹¹ Multivalve surgery,^{4, 5} redo-TV surgery¹² and the use of a 88 ring annulus for TV repair^{10, 13} are independent surgical predictors of PPI need. In the study 89 by Koplan,⁴ TV surgery doubled the risk of PPI in patients with multivalve surgery. Similar 90 observations were recently reported in a large UK multicentre registry of more than 135,000 91 patients with valve replacement. Using single aortic valve replacement as reference, hazard 92 ratio for PPI was 2.22 (95%CI 1.40-3.53, p<0.001) for multivalve surgery including TV 93 replacement, compared to 1.52 (95%CI 1.40-1.65), p<0.001) without TV replacement.⁵ 94 (Figure 1). In the whole registry population, age, male gender, renal impairment and heart 95 failure were identified as independent clinical predictors of PPI requirement. However, these 96 clinical risk factors have not been found in specific populations of TVS patients. In the same 97 groups, no preoperative ECG characteristics were identified to predict postoperative PPI 98 need.^{10, 13} 99

The leading ECG indication for PPI after TV surgery is atrial fibrillation with slow ventricular
 response (57%¹⁰), followed by complete heart block (28%) and sinus node dysfunction.
 Indeed, most of the patients undergoing TV surgery are in permanent atrial fibrillation

(76%¹⁰), explaining why a majority of TV surgery patients needing PPI are implanted with a
 single-chamber VVI/VVIR device (75%¹⁰)

105

106 Timing of PPI: immediate versus late implantations

To date, only one single study brought insights about the timing of PPI after TV surgery.¹⁰ Fifty four percent of the pacemakers were implanted before hospital discharge after a minimum follow-up time of 5 days; most of these patients needed temporary pacing immediately after the surgery. The other 46% patients had delayed implantation up to 8 years post-operatively (Figure 1). A similar increased risk of late conduction disturbances after TV surgery compared to other valve interventions was also shown in the UK registry.⁵

Some teams, mainly in the US, made the choice of immediate PPI using epicardial leads in 113 case of perioperative heart block. In the STS database, 4.2% of the patients with TV repair 114 and 5.6% with TV replacement received permanent epicardial pacemaker at the operative 115 time.³ This strategy is debatable since it is well known that a significant proportion of patients 116 with PPI after cardiac surgery are no longer PM-dependent at long-term follow-up. The 117 proportion is higher for patients implanted for sinus node dysfunction (60-70%) than those 118 implanted for AV block (0-35%).¹⁴ Such observation was also demonstrated in the specific 119 group of TVS patients where up to 65% were no longer PM-dependent during long-term 120 follow-up.^{10, 11} This observation is an additional argument for delaying PPI if possible. Thus, 121 it seems reasonable to apply to TV surgery patients the general guidelines recommendation on 122 123 PPI indications after cardiac surgery, i.e. a period of clinical observation up to 7 days to assess whether the rhythm disturbance is transient and spontaneously resolves. Temporary epicardial 124 leads should be maintained during this observation period. However, in case of complete AV 125 block with low rate escape rhythm, this observation period can be shortened since resolution 126 is unlikely (Class I, level of evidence C).¹⁴ 127

128

129 *Long-term outcomes*

There are very few data in the literature on long-term clinical outcomes after PPI in TV surgery patients. In the series of Jokinen et al on 136 patients with a mean follow-up time of 7.9+4.1 years, survival was better in patients with pacemaker implantation than in patients without pacemaker (P=0.05).¹⁰ However, PPI was significantly associated with a higher incidence of cerebrovascular events (stroke or transient ischemic attack) and of worse functional status (NYHA Class III-IV).

137 <u>APPROACHES FOR DEVICE IMPLANTATION AFTER TRICUSPID VALVE</u> 138 <u>SURGERY</u>

139

140 **1.** Pacemaker implantation in patients with TV surgery

141 Five different options can be discussed i) implant epicardial leads; ii) implant a standard 142 transvenous RV lead; iii) implant a parahissian lead for His-bundle pacing (HBP); iv) implant 143 a coronary sinus lead for left ventricular (LV) pacing only; and v) implant a leadless 144 pacemaker.

145

146 *Epicardial pacing*

Data regarding epicardial pacing after TV surgery in adults are scarce. Indeed, most of the 147 available data are about epicardial device implantation in patients after congenital heart 148 disease repair. Although epicardial devices are efficient to ensure pacing, the reliability of 149 endocardial leads has been shown to be superior compared to epicardial systems.^{15, 16} This is 150 151 particularly true if patients already had open-heart surgeries, since operators may have a hard time to find a portion of ventricle with acceptable pacing thresholds. Although this option has 152 been widely used in the STS registry,³ perioperative implantation of permanent epicardial 153 pacing leads should be reserved for very specific cases of immediate AV block with very low 154 probability of secondary resumption (see paragraph Timing of PPI). An example of epicardial 155 pacemaker implanted after tricuspid valve replacement is shown in Figure 2A. 156

157

158 *RV transvenous leads*

Cardiac implantable electronic device leads can interfere with the function of native tricuspid 159 valves, leading to a significant morbidity and mortality through hemodynamic impairment. In 160 a series published by the Mayo Clinic group, 41 device recipients required TV surgery for 161 severe TV regurgitation caused by previously placed RV transvenous pacemaker or ICD 162 lead.¹⁷ All patients were found to have morphologically normal TV with malfunction caused 163 by the lead, mostly lead adherence or impingement. The TV was repaired or replaced, and the 164 lead removed or positioned and sutured in the posteroseptal or anteroposterior commissure. 165 Recent data suggest that PM leads are associated with a higher risk of TV regurgitation grade 166 3-4 after adjustment for LV systolic dysfunction and pulmonary hypertension, and that PM-167 related regurgitation was associated with a 40% increased mortality.¹⁸ Thus, a thorough 168 consideration has to be made in the decision of implanting transvenous RV leads. 169

The mechanisms leading to lead-induced TV dysfunction are various, either mechanical (TV 170 obstruction, perforation or laceration; lead adherence due to fibrosis causing incomplete TV 171 closure; lead entrapment in the TV apparatus) or functional (pacing-induced dyssynchrony 172 leading to myocardial dysfunction and TV annular dilatation).¹⁹ and requiring a specific 173 based on lead removal/relocation/replacement associated with ΤV management 174 repair/replacement if needed, depending on clinical and echocardiographic data.²⁰ 175

Data regarding the interaction of RV transvenous leads with TV apparatus after valvular 176 repair or replacement are scarce and controversial. Mazine et al reported their experience on 177 791 patients with TV repair between 1997 and 2008, 176 of them having or requiring a 178 subsequent pacemaker implantation.²¹ The presence of a transvenous pacemaker was found to 179 be an independent risk factor for recurrence of TR during follow-up. The presence of a 180 transvenous lead was also found to be a significant independent predictor of late mortality. 181 Conversely, Eleid et al did not find any clear evidence of increased risk of post-operative 182 severe TR in a cohort of 58 patients who underwent a bioprosthetic TV implantation prior to 183 PM/ICD transvenous lead implantation.²² Although more data would be required to clarify the 184 safety of such method, transvalvular lead implantation may appear an acceptable approach for 185 186 patients after TV repair or with a bioprosthetic TV or/and requiring a permanent pacemaker or defibrillator placement. Examples of transvenous lead implantation after bioprostheic valve 187 replacement or repair are shown in Figure 2 (Panel B and panels C and D, respectively). 188

However, we firmly do not recommend, even done and published,²³ positioning a RV
transvenous lead through a mechanical valve due to a high risk of complications, including,
obviously, the risk of lead fracture and valve obstruction.

192

193 *His-bundle pacing*

Compared to ventricular pacing, HBP is a more physiologic form of pacing supposed to 194 preserve normal electrical activation of the ventricles and prevent ventricular dyssynchrony.²⁴ 195 This could be an interesting alternative for treating post-TVS AV blocks, especially as the 196 conduction disorder is nodal in the majority of cases. HBP has been described to be feasible in 197 a majority of patients after prosthetic valve surgery,²⁴ but in the series published so far, only 198 10 patients with TV rings were included and none with TV replacement. From a technical 199 point of view, the TV ring may act as a radiographic marker of the his-bundle and facilitate 200 the identification of the successful site. Interestingly, successful sites of HBP appeared to be 201 at an average distance of 19 mm from the TV ring.²⁴ Further studies will be required to 202 analyze the safety and efficacy of HBP specifically in patients after TV surgery. 203

204

205 *Coronary sinus leads*

Before the advent of transvenous CRT in late 90s', few manuscripts reported cases of permanent ventricular pacing through coronary veins, either due to inadvertent placement of the "RV" lead into the middle cardiac vein with a revised diagnosis obtained from paced RBBB pattern and from the chest-X ray in sagittal view,²⁵⁻²⁷ or with a deliberate CS positioning due to inaccessible RV in patients with congenital heart diseases²⁸⁻³⁰ or after TV replacement.^{26, 31, 32}

Since CRT emerged as a cornerstone therapy for heart failure patients, rare supplementary 212 data have been published in the literature regarding CS pacing after TV surgery. Only one 213 small series of 17 patients (11 TV repairs and 6 TV replacements, including 2 mechanical 214 ones) was recently published. The time interval for PM implantation after TV surgery was 215 around one week. Pacing threshold at implantation was 1.9±0.3V and remained stable after a 216 2-year follow-up.³³ Due to the right atrial dilatation and resulting malposition of the CS 217 218 ostium, CS catheterization and lead placement may be more challenging in this specific situation compared to typical CRT patients. 219

The long-term effects of VVI pacing using only one single LV lead are not very well known.
In observational studies in CRT patients, LV pacing with a single lead seemed to have similar
clinical efficacy and safety compared with biventricular pacing.³⁴

However, there is currently no data regarding the consequences of lateral or postero-lateral LV-only pacing in patients with TV regurgitation-induced pre-existing RV dysfunction and/or pulmonary hypertension. The risk of pacing-induced inverted mechanical dyssynchrony would be theoretically possible, although not clinically demonstrated. Thus, targeting the great cardiac vein might be a good option in such patients, since QRS duration is often shorter and ventricular activation sequence is more homogeneous when pacing from this position (Figure 3). In every case, the CS lead should be positioned in a stable and harmless position.

230

231 Leadless pacemaker

There are currently no large data about the safety and efficacy of leadless pacemakers in patients after TV surgery. In the Nanostim registry, Reddy et al report that 6 (1.1%) out of the 526 patients included had a history of TV repair or bioprosthetic replacement, but, to the best of our knowledge, no specific data was reported yet,³⁵ while in the Micra registry, Reynolds et al do not specify if any of the patients included had prior TV surgery.³⁶ To date, cases reporting a Micra implantation after TV repair³⁷ and TV bioprosthesis surgery^{38, 39} were

reported (Figure 4). The procedures were straightforward, with no complications, and patientsdid not have any valvular dysfunction after the intervention.

To note, leadless pacing can only provide single-chamber ventricular pacing, which can be a limitation for those patients necessitating dual-chamber pacing. However, a high proportion of patients after TV surgery is in atrial fibrillation and will not require the implantation of an atrial lead. Lastly, one major concern of this technique would be the issue of damaging a newly repaired/replaced TV with the delivery tools. Thus, although attractive, this approach will need further evidence regarding its safety profile and the potential need to have a postoperative blanking period, before being largely used in clinical practice.

247

248

2. ICD implantation in patients with TV surgery

249 Four approaches can be discussed for ICD implantation after TV surgery.

The implantation of an epicardial ICD can be proposed, but is of high operative risk in frail patients. A transvenous ICD RV lead implantation may be preferred for those patients after TV repair or bioprosthetic valve replacement (Figure 5, panel A).

Some cases initially reported the safety and efficacy of ICD lead implantation in the coronary 253 sinus (Figure 5, panels B and C),^{40, 41} confirmed by a small study of 6 patients with congenital 254 heart diseases contra-indicated for transvenous RV lead implantation. Lopez et al ICD lead 255 was placed in the middle-cardiac vein, with a defibrillation threshold safety margin of at least 256 10J in all patients.⁴² During follow-up, 1 patient was successfully shocked and 2 had 257 successful antitachycardia pacing and the remaining ones. The only concern of such approach 258 remains the extractability of an ICD lead, with a coil positioned in a tributary vein of the 259 coronary sinus. Further studies will be needed to prove the safety of such approach. 260

Alternatively, an approach associating the implantation of a ventricular sensing lead in the CS and a defibrillation lead floating free in the inferior vena cava has been described in a patient with Ebstein's disease and a bioprosthetic heart valve (Figure 5, panel D), with a stable defibrillation threshold after 1-year follow-up.⁴³

To avoid the potential future issue of TV dysfunction and lead extraction, an attractive option could be the implantation of a subcutaneous ICD (S-ICD) if the patient is eligible and has no indication for pacing (Figure 5, panels E and F). Indeed, S-ICD eliminates the need for vascular access, and therefore, the risk of lead-induced TV dysfunction.⁴⁴ Evidences regarding the safety and efficacy of S-ICD are increasing,⁴⁵⁻⁴⁷ and this major breakthrough in the defibrillation topic could be considered as a perfect alternative for patients after TV surgery, as described in a case recently published.⁴⁸

272

3. The problem of patients with pre-existing transvenous RV leads

In case of a pre-existing RV transvenous lead in a patient requiring TV replacement, two 274 different options may be discussed. First, surgeons may choose to cut the lead, unscrew and 275 remove the distal part of the lead, and leave the proximal part for a percutaneous extraction. 276 Pacing is ensured by implanting an epicardial pacemaker. This solution is suboptimal since 277 extractability of the remaining lead is hampered by the impossibility of using standard 278 dedicated techniques (wires, laser, mechanical tools, ...). Alternatively, a conservative 279 technique can be used, by removing the native TV, and position the prosthesis in the annulus, 280 leaving the RV lead undisturbed outside the TV.^{17, 49, 50} The main concern of this technique 281 would be the occurrence of a device infection. Indeed, percutaneous extraction would be 282 theoretically impossible, and such patients would require a surgical approach for lead 283 removal. The same approach can be used for patients with pre-existing ICD leads, although 284 the risk of lead fracture and subsequent inappropriate therapy may be a serious issue. 285

In case of TV repair not requiring a replacement, the technique recently described by Raman can be used, where ICD or PM leads are mobilized and detached if needed from the TV leaflets, then repositioned in the cleft between the septal and the inferior/posterior leaflets with suture approximation of the leaflets above the cleft, and eventually an annuloplasty can be performed if needed.^{20, 51}

291

292 PRACTICAL RECOMMENDATIONS - CONCLUSION

The annual number of TV surgeries is continuously increasing, and some of these patients will require immediately after the surgery or later on a PM or ICD device implantation. Therefore, one has to be prepared to consider all the benefits and drawbacks of the potential options in these situations, aiming to obtain a safe and efficient pacing/defibrillation without damaging the surgical effort. We propose the following recommendations (Tables 1 and 2):

- In case of immediate AVB with a low chance of AV conduction resumption
 (multivalve surgery,^{4, 5} redo-TV surgery¹² and the use of a ring annulus for TV
 repair^{10, 13}), an epicardial pacemaker should be implanted.
- If the AVB occurs late, the preferred options in patients with repaired/bioprosthetic
 TV would be to implant either a regular transvenous lead or a CS lead. Although
 assumed to be an attractive solution, leadless PM implantation will require further
 safety evidence before it can be largely used in this type of patients. In patients with

- mechanical prosthesis, the only options are the implantation of an epicardial PM or a
 regular PM with a CS lead.
- For patients requiring ICD implantation after TV surgery, we recommend implanting a
 S-ICD if the patient is eligible and does not require pacing. Otherwise, a regular RV
 transvenous lead should be implanted in patients with repaired/bioprosthetic TV, while
 an epicardial ICD should be proposed for those with mechanical prosthesis.
- 311

312 **REFERENCES**

- 313
- Baumgartner H, Falk V, Bax JJ, et al. 2017 ESC/EACTS Guidelines for the management of valvular heart disease: The Task Force for the Management of Valvular Heart Disease of the European Society of Cardiology (ESC) and the European Association for Cardio-Thoracic Surgery (EACTS). Eur Heart J. 2017.
- Nishimura RA, Otto CM, Bonow RO, et al. 2014 AHA/ACC guideline for the management of patients with valvular heart disease: executive summary: a report of the American College of Cardiology/American Heart Association Task Force on Practice Guidelines. J Am Coll Cardiol. 2014;63:2438-2488.
- 322 3. Kilic A, Saha-Chaudhuri P, Rankin JS, Conte JV. Trends and outcomes of tricuspid
 valve surgery in North America: an analysis of more than 50,000 patients from the
 Society of Thoracic Surgeons database. Ann Thorac Surg. 2013;96:1546-1552;
 discussion 1552.
- Koplan BA, Stevenson WG, Epstein LM, Aranki SF, Maisel WH. Development and
 validation of a simple risk score to predict the need for permanent pacing after cardiac
 valve surgery. J Am Coll Cardiol. 2003;41:795-801.
- Leyva F, Qiu T, McNulty D, Evison F, Marshall H, Gasparini M. Long-term
 requirement for pacemaker implantation after cardiac valve replacement surgery.
 Heart Rhythm. 2017;14:529-534.
- Hwang HY, Kim KH, Kim KB, Ahn H. Mechanical tricuspid valve replacement is not
 superior in patients younger than 65 years who need long-term anticoagulation. Ann
 Thorac Surg. 2012;93:1154-1160.
- Rizzoli G, Vendramin I, Nesseris G, Bottio T, Guglielmi C, Schiavon L. Biological or
 mechanical prostheses in tricuspid position? A meta-analysis of intra-institutional
 results. Ann Thorac Surg. 2004;77:1607-1614.

- Said SM, Burkhart HM, Schaff HV, Johnson JN, Connolly HM, Dearani JA. When
 should a mechanical tricuspid valve replacement be considered? J Thorac Cardiovasc
 Surg. 2014;148:603-608.
- 341 9. Scully HE, Armstrong CS. Tricuspid valve replacement. Fifteen years of experience
 342 with mechanical prostheses and bioprostheses. J Thorac Cardiovasc Surg.
 343 1995;109:1035-1041.
- Jokinen JJ, Turpeinen AK, Pitkanen O, Hippelainen MJ, Hartikainen JE. Pacemaker
 therapy after tricuspid valve operations: implications on mortality, morbidity, and
 quality of life. Ann Thorac Surg. 2009;87:1806-1814.
- Mar PL, Angus CR, Kabra R, Migliore CK, Goswami R, John LA, Tu Y,
 Gopinathannair R. Perioperative predictors of permanent pacing and long-term
 dependence following tricuspid valve surgery: a multicentre analysis. Europace. 2017.
- Jeganathan R, Armstrong S, Al-Alao B, David T. The risk and outcomes of
 reoperative tricuspid valve surgery. Ann Thorac Surg. 2013;95:119-124.
- Jouan J, Mele A, Florens E, Chatellier G, Carpentier A, Achouh P, Fabiani JN.
 Conduction disorders after tricuspid annuloplasty with mitral valve surgery:
 Implications for earlier tricuspid intervention. J Thorac Cardiovasc Surg. 2016;151:99103.
- Brignole M, Auricchio A, Baron-Esquivias G, et al. 2013 ESC guidelines on cardiac pacing and cardiac resynchronization therapy: the task force on cardiac pacing and resynchronization therapy of the European Society of Cardiology (ESC). Developed in collaboration with the European Heart Rhythm Association (EHRA). Europace.
 2013;15:1070-1118.
- 15. Esperer HD, Mahmoud FO, von der Emde J. Is epicardial dual chamber pacing a
 realistic alternative to endocardial DDD pacing? Initial results of a prospective study.
 Pacing Clin Electrophysiol. 1992;15:155-161.
- McLeod CJ, Attenhofer Jost CH, Warnes CA, Hodge D, 2nd, Hyberger L, Connolly
 HM, Asirvatham SJ, Dearani JA, Hayes DL, Ammash NM. Epicardial versus
 endocardial permanent pacing in adults with congenital heart disease. J Interv Card
 Electrophysiol. 2010;28:235-243.
- Lin G, Nishimura RA, Connolly HM, Dearani JA, Sundt TM, 3rd, Hayes DL. Severe
 symptomatic tricuspid valve regurgitation due to permanent pacemaker or implantable
 cardioverter-defibrillator leads. J Am Coll Cardiol. 2005;45:1672-1675.

- 371 18. Delling FN, Hassan ZK, Piatkowski G, Tsao CW, Rajabali A, Markson LJ,
 372 Zimetbaum PJ, Manning WJ, Chang JD, Mukamal KJ. Tricuspid Regurgitation and
 373 Mortality in Patients With Transvenous Permanent Pacemaker Leads. Am J Cardiol.
 374 2016;117:988-992.
- Al-Bawardy R, Krishnaswamy A, Bhargava M, Dunn J, Wazni O, Tuzcu EM, Stewart
 W, Kapadia SR. Tricuspid regurgitation in patients with pacemakers and implantable
 cardiac defibrillators: a comprehensive review. Clin Cardiol. 2013;36:249-254.
- 20. Chang JD, Manning WJ, Ebrille E, Zimetbaum PJ. Tricuspid Valve Dysfunction
 Following Pacemaker or Cardioverter-Defibrillator Implantation. J Am Coll Cardiol.
 2017;69:2331-2341.
- Mazine A, Bouchard D, Moss E, Marquis-Gravel G, Perrault LP, Demers P, Carrier
 M, Cartier R, Pellerin M. Transvalvular pacemaker leads increase the recurrence of
 regurgitation after tricuspid valve repair. Ann Thorac Surg. 2013;96:816-822.
- Eleid MF, Blauwet LA, Cha YM, Connolly HM, Brady PA, Dearani JA, Espinosa RE.
 Bioprosthetic tricuspid valve regurgitation associated with pacemaker or defibrillator
 lead implantation. J Am Coll Cardiol. 2012;59:813-818.
- 387 23. Sierra J, Rubio J. Transvenous right ventricular pacing in a patient with tricuspid
 388 mechanical prosthesis. J Cardiothorac Surg. 2008;3:42.
- 389 24. Sharma PS, Subzposh FA, Ellenbogen KA, Vijayaraman P. Permanent His-bundle
 390 pacing in patients with prosthetic cardiac valves. Heart Rhythm. 2016;14:59-64.
- 391 25. Kemp A, Kjersgaard Johansen J, Kjaergaard E. Malplacement of endocardial
 392 pacemaker electrodes in the middle cardiac vein. Acta Med Scand. 1976;199:7-11.
- 26. Lee ME. Special considerations in ventricular pacing in patients with tricuspid valve
 disease. Ann Thorac Surg. 1983;36:89-92.
- 395 27. Shettigar UR, Loungani RR, Smith CA. Inadvertent permanent ventricular pacing
 396 from the coronary vein: an electrocardiographic, roentgenographic, and
 397 echocardiographic assessment. Clin Cardiol. 1989;12:267-274.
- Blackburn ME, Gibbs JL. Ventricular pacing from the coronary sinus of a patient with
 a Fontan circulation. Br Heart J. 1993;70:578-579.
- 400 29. Goldstein DJ, Rabkin D, Spotnitz HM. Unconventional approaches to cardiac pacing
 401 in patients with inaccessible cardiac chambers. Ann Thorac Surg. 1999;67:952-958.
- **30.** Rosenthal E, Qureshi SA, Crick JC. Successful long-term ventricular pacing via the
 coronary sinus after the Fontan operation. Pacing Clin Electrophysiol. 1995;18:21032105.

- Bai Y, Strathmore N, Mond H, Grigg L, Hunt D. Permanent ventricular pacing via the
 great cardiac vein. Pacing Clin Electrophysiol. 1994;17:678-683.
- 407 32. Conti S, Liotta C, Virgilio A, Tamburino C, Calvi V. Left ventricular pacing in a
 408 patient with a mechanichal tricuspid prosthesis and high surgical risk. World J
 409 Cardiovasc Dis. 2014;4:567-569.
- 33. Sideris S, Drakopoulou M, Oikonomopoulos G, Gatzoulis K, Stavropoulos G,
 Limperiadis D, Toutouzas K, Tousoulis D, Kallikazaros I. Left Ventricular Pacing
 through Coronary Sinus Is Feasible and Safe for Patients with Prior Tricuspid Valve
 Intervention. Pacing Clin Electrophysiol. 2016;39:378-381.
- 414 34. Touiza A, Etienne Y, Gilard M, Fatemi M, Mansourati J, Blanc JJ. Long-term left
 415 ventricular pacing: assessment and comparison with biventricular pacing in patients
 416 with severe congestive heart failure. J Am Coll Cardiol. 2001;38:1966-1970.
- 417 35. Reddy VY, Exner DV, Cantillon DJ, et al. Percutaneous Implantation of an Entirely
 418 Intracardiac Leadless Pacemaker. N Engl J Med. 2015;373:1125-1135.
- 419 36. Reynolds D, Duray GZ, Omar R, et al. A Leadless Intracardiac Transcatheter Pacing
 420 System. N Engl J Med. 2016;374:533-541.
- Tang GH, Kaple R, Cohen M, Dutta T, Undemir C, Ahmad H, Poniros A, Bennett J,
 Feng C, Lansman S. First percutaneous Micra leadless pacemaker implantation and
 tricuspid valve repair with MitraClip NT for lead-associated severe tricuspid
 regurgitation. EuroIntervention. 2017;12:e1845-e1848.
- 425 38. Kerwin SA, Mayotte MJ, Gornick CC. Transcatheter pacemaker implantation in a
 426 patient with a bioprosthetic tricuspid valve. J Interv Card Electrophysiol. 2015;44:89427 90.
- 428 39. Boveda S, Durand P, Combes S, Mariottini CJ. Leadless pacemaker surrounded by
 429 three valvular prostheses. Heart Rhythm. 2017;14:1421.
- 430 40. Gradaus R, Eckardt L, Wedekind H, Loher A, Bocker D. Transvenous ICD
 431 implantation after artificial tricuspid valve replacement. A new approach placing a
 432 transvenous ICD lead in the mid cardiac vein of the coronary sinus. Z Kardiol.
 433 2005;94:588-591.
- 434 41. Srinivasan NT, Segal OR. Biventricular pacing and coronary sinus ICD lead
 435 implantation in a patient with a mechanical tricuspid valve replacement. J Cardiol
 436 Cases. 2015:180-182.
- 437 42. Lopez JA. Implantable cardioverter defibrillator lead placement in the middle cardiac
 438 vein after tricuspid valve surgery. Europace. 2012;14:853-858.

- 439 43. Grimard C, May MA, Mabo P, Babuty D. An original defibrillation lead implantation
 440 to avoid tricuspid prosthesis damage. Europace. 2009;12:589-590.
- 441 44. Lewis GF, Gold MR. Clinical experience with subcutaneous implantable cardioverter442 defibrillators. Nat Rev Cardiol. 2015;12:398-405.
- 443 45. Bardy GH, Smith WM, Hood MA, et al. An entirely subcutaneous implantable
 444 cardioverter-defibrillator. N Engl J Med. 2010;363:36-44.
- 445 46. Burke MC, Gold MR, Knight BP, et al. Safety and Efficacy of the Totally
 446 Subcutaneous Implantable Defibrillator: 2-Year Results From a Pooled Analysis of the
 447 IDE Study and EFFORTLESS Registry. J Am Coll Cardiol. 2015;65:1605-1615.
- 448 47. Weiss R, Knight BP, Gold MR, Leon AR, Herre JM, Hood M, Rashtian M, Kremers
 449 M, Crozier I, Lee KL, Smith W, Burke MC. Safety and efficacy of a totally
 450 subcutaneous implantable-cardioverter defibrillator. Circulation. 2013;128:944-953.
- 451 48. Arias MA, Pachon M, Akerstrom F, Puchol A, Sanchez-Perez A, Rodriguez-Padial L.
 452 Subcutaneous Defibrillator: Role in the Prevention of Sudden Cardiac Death in the
 453 Setting of Mechanical Tricuspid Prosthesis. Rev Esp Cardiol. 2016;69:343-345.
- 454 49. Aris A, Callejo F, Cobiella J, Maestre ML. Tricuspid valve replacement in the
 455 presence of an endocardial pacemaker electrode. J Heart Valve Dis. 2004;13:523-524.
- 456 50. Molina JE, Roberts CL, Benditt DG. Long-term follow-up of permanent transvenous
 457 pacing systems preserved during tricuspid valve replacement. Ann Thorac Surg.
 458 2010;89:318-320.

459 51. Raman J, Sugeng L, Lai DT, Jeevanandam V. Complex Tricuspid Valve Repair in 460 Patients With Pacer Defibrillator-Related Tricuspid Regurgitation. Ann Thorac Surg. 461 2016;101:1599-1601.

462

464 **<u>TABLES</u>**

465

466 Table 1: Practical recommendations for patients requiring pacemaker implantation

467 after tricuspid valve surgery.

	Immediate AVB with low chance of AV conduction resumption	Post-operative AVB					
		Epicardial leads	RV transvenous leads	CS leads	Leadless PM	His-bundle pacing	
TV repair	Consider implanting an epicardial PM	+	++	+	+(*)	+	
TV bioprosthesis		+	++	++	+ (*)	+	
TV mechanical prosthesis		++	0	++	0	0	

468

* after a post-operative blanking period of 1-3 months before considering implantation

470

471

- 472 Table 2: Practical recommendations for patients requiring an implantable cardioverter-
- 473 defibrillator after tricuspid valve surgery.

	Post-operative need for an ICD						
	Epicardial ICD	RV transvenous ICD lead	CS ICD lead	S-ICD			
TV repair	+	+++ (*)	0/+	+++ (**)			
TV bioprosthesis	+	+++ (*)	0/+	+++ (**)			
TV mechanical prosthesis	++ (*)	0	0/+	+++ (**)			

474

475 * indication for pacing, ** no indication for pacing

477 **FIGURES**

478

479 Figure 1: Incidence of a new permanent pacemaker implantation during long-term
480 follow-up after cardiac surgery. Adapted from Leyva et al.⁵ Published with permission of
481 the Publisher.

482

- 483 <u>Figure 2:</u> X-ray showing an epicardial pacemaker after TV (arrow) and mitral valve
 484 replacement (panel A) and a dual chamber pacemaker with transvenous leads after TV
 485 annuloplasty (arrow, panel B) and TV replacement (arrow, panel C).
- 486

487 Figure 3: LV-pacing only through a CS lead placed in the great cardiac vein in a patient
 488 with mechanical TV and mitral valve replacement. Adapted from Conti el al.³² Published
 489 with permission of the Publisher.

490

- 491 Figure 4: Implantation of Micra leadless pacemaker in two patients with bioprosthetic
 492 TV. Adapted from Kerwin SA et al³⁸ and from Boveda S et al.³⁹ Published with permission
 493 of the Publishers.
- 494

Figure 5: ICD implantation after TV surgery. Transvenous lead implantation after TV 495 repair and annuloplasty (arrow, panel A). Implantation of a CS-ICD lead: selective 496 497 angiography of the coronary sinus in left anterior oblique projection, with mechanical TV and mitral valve; an ICD lead was positioned in the mid-lateral branch of CS (panels B and C, 498 adapted from Srinivasan et al⁴¹, Published with permission of the Publisher.). Example of a 499 defibrillation lead positioned with the proximal coil in the inferior vena cava associated with a 500 501 pacing and sensing lead in the CS (panel D, full and dotted arrow, respectively, adapted from Grimard C et al⁴³, Published with permission of the Publisher.). Implantation of a 502 subcutaneous ICD in a patient with a mechanical TV (panel E and F, adapted from Arias MA 503 et al⁴⁸, Published with permission of the Publisher. Copyright © 2015 Sociedad Española de 504 Cardiologia. Published by Elsevier Spain, S.L. All rights reserved). 505

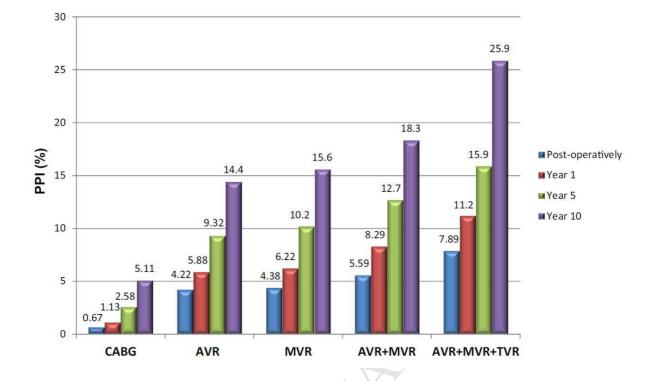

CER CER

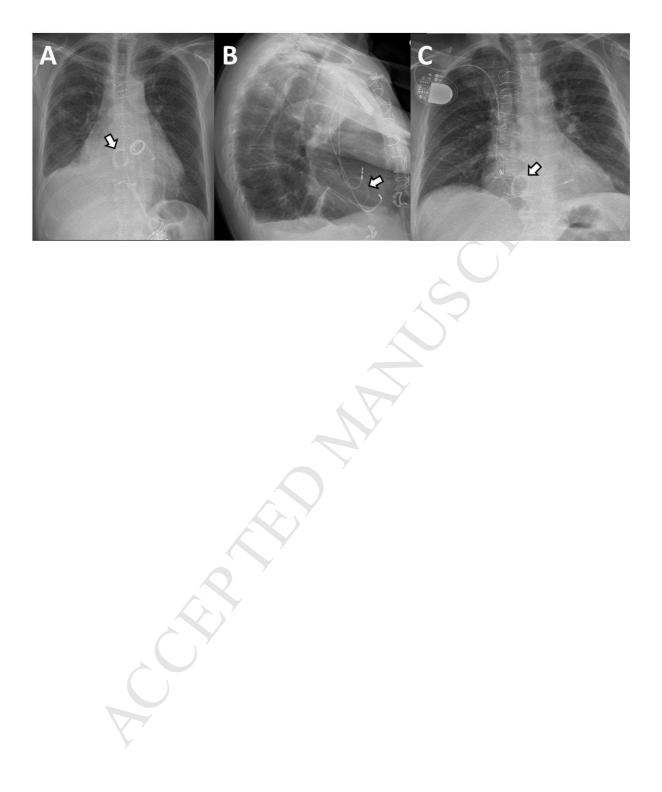

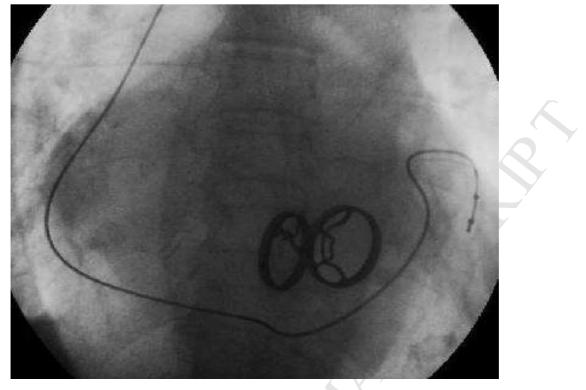

A

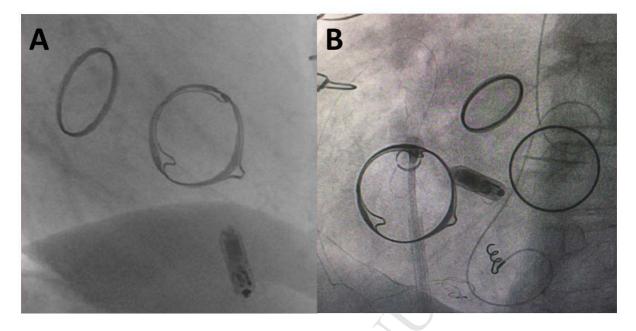

CBR HER

